

VOCHTLETSEL

- 51 jarige vrouw met abdominale sepsis a.g.v. faecale contaminatie post-op. Geïnfecteerde wond met **Candida Albicans**
- History:
 - Obesitas, beperkte mobiliteit, arthritis, full-thickness dehiscencie, sepsis, anemie, vochtletsel billen.
- Eerdere behandeling:
 - Barrière spray gedurende 8 dagen, ineffectief, geen verbetering.
- Protocol:
 - Medihoney® Barrier Cream 3 x daags gedurende 10 dagen. "Complete healing"



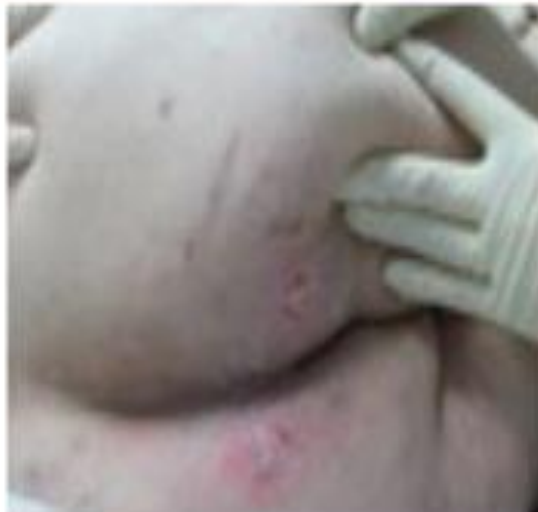

Figure 5: photograph taken prior to any treatment for moisture damage



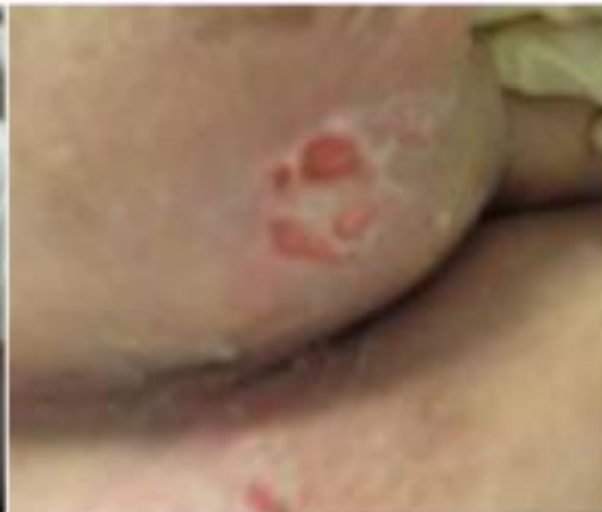

Figure 6: photograph taken after 8 days following treatment with traditional barrier spray



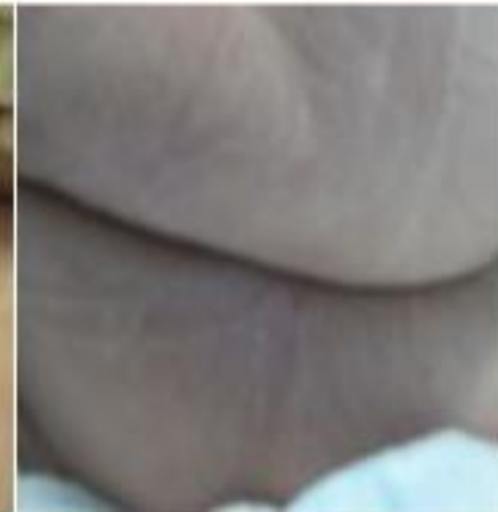

Figure 7: photograph 10 days after commencement of Medihoney treatment