

Intertrigo (smetten)



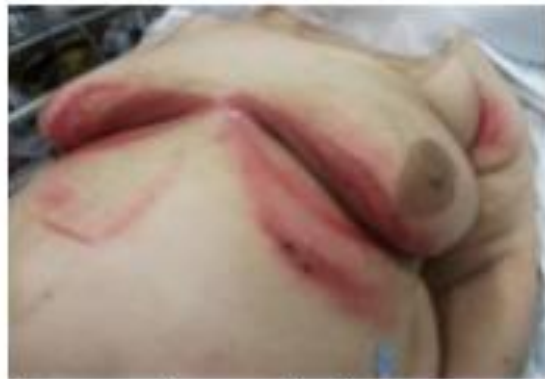

Figure 1a: photograph taken upon admission



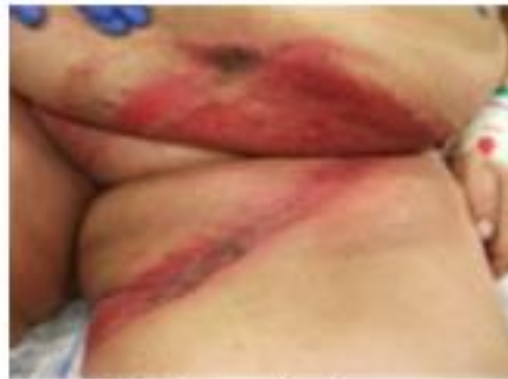

Figure 1b: photograph taken upon admission



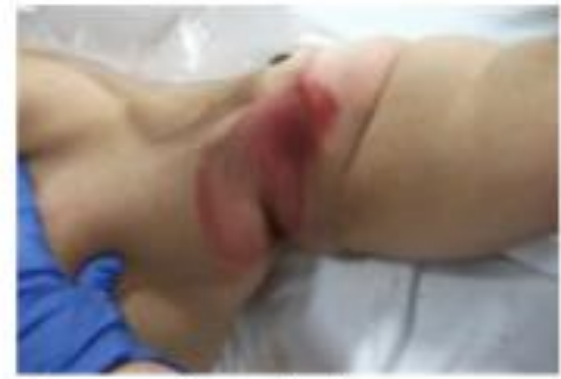

Figure 1c: photograph taken upon admission



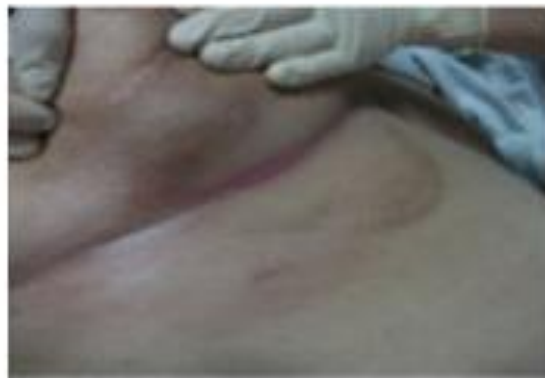

Figure 2a: photograph taken 3.5 weeks after admission



Figure 2b: photograph taken 3.5 weeks after admission



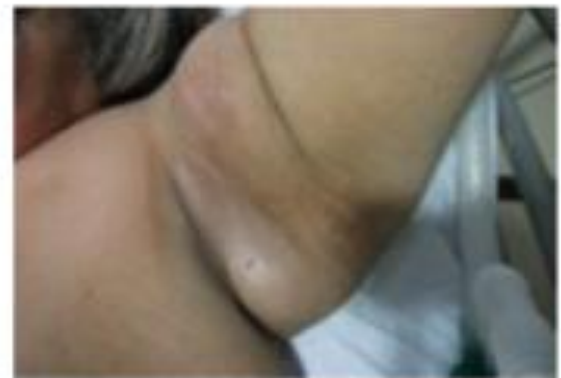

Figure 2c: photograph taken 3.5 weeks after admission